Antenatal growth chart

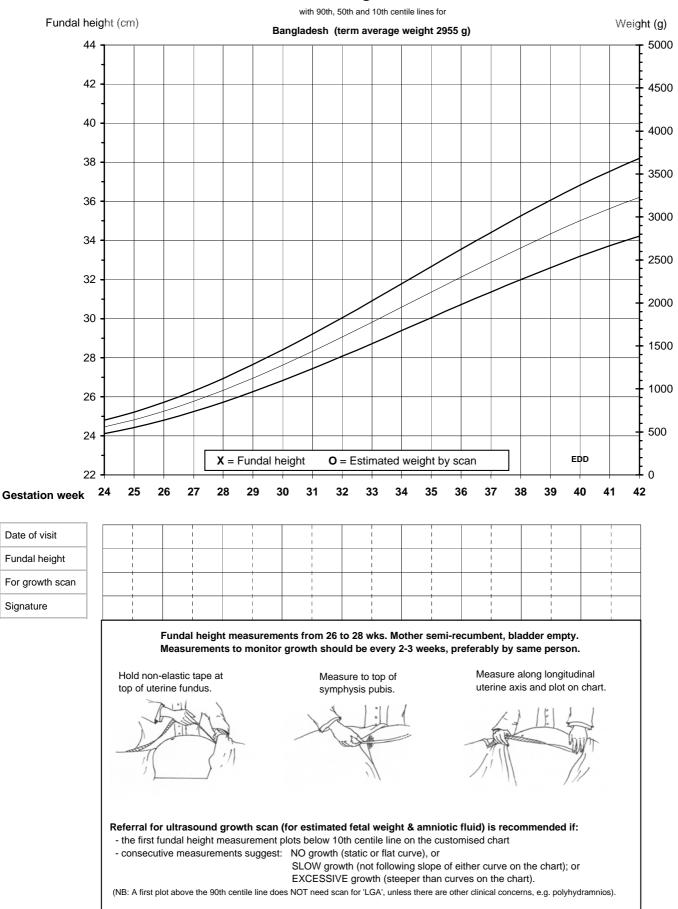

Following ultrasound, if the assessment is: 1. Normal => revert to serial fundal height measurement.

2. Abnormal => refer for urgent obstetric review +/- Doppler.